

This Provisional PDF corresponds to the article as it appeared upon acceptance. Fully formatted PDF and full text (HTML) versions will be made available soon.

Angiogenic gene expression and vascular density are reflected in ultrasonographic features of synovitis in early Rheumatoid Arthritis: an observational study

Arthritis Research & Therapy (2015) 17:58

doi:10.1186/s13075-015-0567-8

Stephen Kelly (stephenkelly@bartshealth.nhs.uk)
Michele Bombardieri (m.bombardieri@qmul.ac.uk)
Frances Humby (f.humby@qmul.ac.uk)
Nora Ng (norang@doctors.org.uk)
Alessandra Marrelli (alessandramarrelli@tiscali.it)
Sudeh Riahi (s.riahi@qmul.ac.uk)
Maria DiCicco (m.dicicco@qmul.ac.uk)
Arti Mahto (a.mahto@qmul.ac.uk)
Lu Zou (lu.zou@qmul.ac.uk)
Debasish Pyne (Dev.pyne@bartshealth.nhs.uk)
Rebecca E Hands (r.e.hands@qmul.ac.uk)
Costantino Pitzalis (c.pitzalis@qmul.ac.uk)

Published online: 13 March 2015

ISSN 1478-6354

Article type Research article

Submission date 20 June 2014

Acceptance date 19 February 2015

Article URL <http://dx.doi.org/10.1186/s13075-015-0567-8>

Like all articles in BMC journals, this peer-reviewed article can be downloaded, printed and distributed freely for any purposes (see copyright notice below).

Articles in BMC journals are listed in PubMed and archived at PubMed Central.

For information about publishing your research in BMC journals or any BioMed Central journal, go to <http://www.biomedcentral.com/info/authors/>

Angiogenic gene expression and vascular density are reflected in ultrasonographic features of synovitis in early Rheumatoid Arthritis: an observational study

Stephen Kelly^{1*}

* Corresponding author

Email: stephenkelly@bartshealth.nhs.uk

Michele Bombardieri²

Email: m.bombardieri@qmul.ac.uk

Frances Humby²

Email: f.humby@qmul.ac.uk

Nora Ng²

Email: norang@doctors.org.uk

Alessandra Marrelli²

Email: alessandramarrelli@tiscali.it

Sudeh Riahi²

Email: s.riahi@qmul.ac.uk

Maria DiCicco²

Email: m.dicicco@qmul.ac.uk

Arti Mahto²

Email: a.mahto@qmul.ac.uk

Lu Zou²

Email: lu.zou@qmul.ac.uk

Debasish Pyne¹

Email: Dev.pyne@bartshealth.nhs.uk

Rebecca E Hands²

Email: r.e.hands@qmul.ac.uk

Costantino Pitzalis²

Email: c.pitzalis@qmul.ac.uk

¹ Rheumatology Department, Barts Health NHS trust Mile End hospital, London EH1 4DG, UK

² Queen Mary University of London, Centre for Experimental Medicine and Rheumatology, William Harvey Research Institute, Charterhouse Square, London EC1M 6BQ, UK

Abstract

Introduction

Neovascularization contributes to the development of sustained synovial inflammation in the early stages of Rheumatoid Arthritis. Ultrasound (US) provides an indirect method of assessing synovial blood flow and has been shown to correlate with clinical disease activity in patients with Rheumatoid Arthritis. This study examines the relationship of US determined synovitis with synovial vascularity, angiogenic / lymphangiogenic factors and cellular mediators of inflammation in a cohort of patients with early Rheumatoid Arthritis (RA) patients prior to therapeutic intervention with disease modifying therapy or corticosteroids.

Methods

An ultrasound guided synovial biopsy of the supra-patella pouch was performed in 12 patients with early RA prior to treatment. Clinical, US and biochemical assessments were undertaken prior to the procedure. Ultrasound images and histological samples were obtained from the supra-patella pouch. Histological samples were stained for Factor VIII and α -SMA (α -smooth muscle actin). Using digital imaging analysis a vascular area score was recorded. QT-PCR (quantitative-PCR) of samples provided quantification of angiogenic and lymphangiogenic gene expression and immunohistochemistry stained tissue was scored for macrophage, T cell and B cell infiltration using an existing semi-quantitative score.

Results

Power Doppler showed a good correlation with histological vascular area (Spearman $r = 0.73$) and angiogenic factors such as vascular endothelial growth factor- A (VEGF-A), Angiopoietin 2 and Tie-2. In addition, lymphangiogenic factors such as VEGF-C and VEGF-R3 correlated well with US assessment of synovitis. A significant correlation was also found between power Doppler and synovial thickness, pro-inflammatory cytokines and sub-lining macrophage infiltrate. Within the supra-patella pouch there was no significant difference in US findings, gene expression or inflammatory cell infiltrate between any regions of synovium biopsied.

Conclusion

Ultrasound assessment of synovial tissue faithfully reflects synovial vascularity. Both grey scale and power Doppler synovitis in early RA patients correlate with a pro-angiogenic and lymphangiogenic gene expression profile. In early RA both grey scale and power Doppler synovitis are associated with a pro-inflammatory cellular and cytokine profile providing considerable validity in its use as an objective assessment of synovial inflammation in clinical practice.

Introduction

Neovascularization is defined as the development of new blood vessels from the existing microvascular bed. It involves a number of steps including endothelial cell division, selective degradation of vascular basement membranes, alteration of the surrounding extracellular matrix and endothelial cell migration [1,2]. Furthermore, variation in the expression of angiogenic regulators, such as VEGF and angiopoietin proteins, helps mediate this process and can be detected in synovial tissue [3-5]. Similarly, pro-inflammatory cytokines, such as TNF- α , IL-1 and IL-6, are thought to have a direct influence on new vessel formation within the synovium via VEGF-dependent pathways [6]. Thus a concert of angiogenic factors is at work within the rheumatoid synovium to promote new vessel formation. This is an early, critical aspect to synovial pannus formation and facilitates the perpetuation of the inflammatory process within synovial joints [7]. In addition, lymphatic vessel formation (lymphangiogenesis) is also an important factor for normal tissue homeostasis and can be detected in rheumatoid synovial tissue. Lymphatic vascular networks have previously been described in both patients and animal models of arthritis with VEGF-C, and its ligand VEGF-R3, appearing to promote sprouting of lymphatic vessels in a similar fashion to neoangiogenesis [8-10].

Ultrasound imaging of synovial joints provides an objective assessment of synovial hypertrophy, referred to as grey-scale synovitis, and vascular flow within the synovium, Power Doppler signal. Imaging of this network of new vessels within hypertrophied synovial tissue is purported to provide indirect evidence of tissue inflammation. Previous authors have correlated PDS and both macroscopic and microscopic synovial vascularity assessments [11-15]. Most recently, Anderson et. al. demonstrated that Doppler colour fraction was associated with immunohistochemical staining for von Willebrand factor [15]. However the relationship of US measures of synovitis and synovial tissue angiogenic factors, inflammatory cytokines and vessel density has not been previously explored. The aims of this study were to firstly, examine the variability of ultrasonographic measures of synovitis and synovial vascularity within the knee joint of patients with early Rheumatoid Arthritis. Secondly, examine the relationship of histological vascular density and Power Doppler signal assessment. Finally, using gene expression, correlate both synovial hypertrophy and Power Doppler signal with vascular mediators of angiogenesis, lymphangiogenesis and pro-inflammatory cytokines.

Methods

Patients

12 patients with early Rheumatoid Arthritis were recruited as part of an ongoing study in patients with early inflammatory arthritis. Disease duration was considered to be from reported symptom onset. All patients were recruited from the early arthritis clinic within the department of rheumatology, Barts Health NHS Trust. All patients had a clinically involved knee joint and fulfilled the ACR diagnostic criteria (1987) for Rheumatoid Arthritis. Patients were treatment naive prior to all assessment and received a clinical assessment; ultrasound examination and ultrasound guided synovial biopsy from the supra-patella pouch. All procedures were performed following written informed consent and were approved by Kings College hospital, London, ethics committee (REC 05/Q0703/198).

Ultrasound guided synovial biopsy technique

US guided synovial biopsy and standard US images were performed using a GE Logic 9 ultrasound machine with a 2-dimensional M12L transducer as previously described [16]. Using a 14G Quick-Core® Biopsy Needle (Cook medical, Limerick, Ireland), tissue was harvested from the medial, middle and lateral aspects of the supra-patella pouch. The needle biopsy was repeatedly positioned in each of the three segments and the ultrasound probe used to guide the throw of the needle into the correct anatomical position. A minimum of 6 samples were retrieved from each region of interest (typically 6–10 samples). Samples were retrieved from each region and separately processed for immunohistochemistry and RNA extraction.

Ultrasound score

Ultrasound images of the knee and supra-patella pouch (SPP) were recorded by a single operator (MD) and analyzed by two independent examiners (SK, NN) blinded to the clinical and histological data. Three standardized, 3 second cine loops, were recorded pre-biopsy from i) the midline SPP pouch ii) medial SPP pouch iii) lateral SPP pouch corresponding to region of synovial tissue sampling with the knee in 30 degrees of flexion. A single sonographer acquired all images. The area demonstrating the maximum Doppler and synovial thickness, within each third of the suprapatella pouch, was selected. Training was provided along side an atlas of probe positions to guide image acquisition. The superior border of the patella was visualized prior to image acquisition. The medial corner of the upper border of the patella corresponding to the base of the medial US image and the lateral corner similarly corresponding to the base of the lateral US image. The midline image included the quadriceps tendon as it inserts into the patella with visualization of the pre-patella fat pad lying superior to the suprapatella pouch. Synovial tissue was defined as hypoechoic non-compressible intra-articular tissue. Power Doppler settings were adjusted to the lowest permissible pulse repetition frequency to maximize sensitivity. Maximum colour gain was used without creating artifactual noise. A standard depth of 3.8 cm was used for each image acquisition. Quantitative analysis of the recorded cine loops were performed using Image J (NIH, [17]. 1997–2008) non-proprietary freeware. A dedicated macro was used. The use of a cine loop allows selection of the maximal Doppler signal in that particular region of interest given the variations with blood flow with cardiac output. The software facilitates manual drawing of the outline of the synovium within the supra-patellar pouch. Care was taken to isolate synovial fluid from the region of interest. The output of the software provides information on the image selected and corresponding pixel count for both synovial area and Doppler signal. Quantitative measurements provided included synovial area quantitative score (SQuant) and power Doppler area quantitative score (PQuant), high intensity power Doppler signal (representing high velocity blood flow) over a predetermined colour threshold (PDHi) and a ratio of synovial to Doppler area (PQuant/SQuant). A qualitative score was applied to both the grey scale synovial thickness (SSS - Synovial Semi-quantitative Score) and total power Doppler vascular signal, (PSS - Power Doppler Semi-quantitative Score) for each region of the SPP on a 0–3 ordinal scale. Images were scored quantitatively and qualitatively by two experienced readers (NN and SK) with good agreement (Grey scale synovial thickness - ICC 0.87, Power Doppler ICC 0.96).

Synovial tissue processing

Each synovial specimen was divided into two parts: one was formalin fixed and paraffin embedded for immunohistologic analysis and the second was stored in RNA later (AMBION) at -80°C until RNA extraction and QT.PCR analysis.

Immunohistochemistry

Paraffin embedded tissue specimens were cut in consecutive 3 μm -thick sections. A haematoxylin and eosin stain was performed to ensure tissue morphology was preserved: only tissue sections with an intact lining layer were used and tissue was graded according to a previously reported scoring system (Krenn synovitis score) [18]. Immunohistochemistry stained specimens for T-cells, macrophages and plasma cells (CD3, CD68 & CD138 respectively) are scored on a 5 point scale: 0–4 depending on the increasing number of positively stained cells calibrated against a standardised atlas [19].

To quantify vascular density in the synovial tissue in terms of both number and size of vessels profiles, a double immunofluorescent staining for factor VIII and α -SMA was used. The following primary antibodies were used for immunofluorescence analysis: mouse anti human factor VIII (clone F8/86; Dako, Glostrup, Denmark), Cy3 conjugated mouse anti α -SMA (clone 1A4; Sigma, Missouri, USA). The appropriate secondary antibody for Factor VIII was obtained from Invitrogen, Paisley, UK. As negative control irrelevant isotype – matched antibodies (Dako, Glostrup, Denmark) were used. Briefly, antigen retrieval was performed by heating for 35 minutes at 95°C in Dako Target Retrieval Solution. Sections were then washed in Tris Buffered saline, incubated with protein block (Dako, Glostrup, Denmark) and then in the first primary antibody for one hour (mouse anti human factor-VIII using antibody dilution of 1:50). After washing, the appropriate Alexa-488 conjugated secondary antibody was applied for 30 minutes; sections were then washed and the directly conjugated second primary antibody, α -SMA, was added at dilution of 1:200. Synovial tissue was counterstained with 4'-6-diamidino-2-phenylindole (DAPI) and mounted with anti fade mounting medium. To obtain a more representative assessment of synovial vascularity all available synovial specimens were cut and stained at two different cutting levels, 50 μm apart. Sections without a defined synovial lining, or with folded areas after staining, were omitted from the analysis. Assessors of histological scores and vascular area assessments were blinded to patient characteristics and ultrasound findings.

Digital image analysis for synovial vascularity evaluation

One observer blinded to patients and clinical data, performed both image acquisition and subsequent image analysis for all the sections. Digital images of immunofluorescent stained synovial blood vessels, were acquired at 20X magnification on a fully automated Olympus BX61 microscope, captured using a video camera and then digitized using Cell P image analysis software. Each acquisition was performed in one single session for each vascular marker, factor-VIII and α -SMA, respectively, with fixed variable as derived from the calibration. The obtained factor-VIII and α -SMA stained images were saved in jpeg format and used for the subsequent digital images analysis. A selected area was defined as the region of interest (ROI) for both blood vessel density evaluation and digital vessel size analysis. The vascular objects greater than 10 μm in diameter were quantified within the selected ROI, using Cell P analysis software and expressed as blood vessel numerical density (number of vessel per square millimeter - BV / mm^2) and vessel fractional area (synovial vascular area -

SVA / mm²) respectively (Figure 1A). Vessels were sub-categorised using a unique colour based on blood vessel area (Figure 1B). Vascular density, cellular markers of inflammation and US parameters were assessed for each region within the SPP (Figure 1C).

Figure 1 Synovial tissue stained with Factor VIII demonstrating vessels and gated digital analysis for different sized vessels. A: Digital image of immunofluorescent stained synovial blood vessels at 20X magnification (Olympus BX60 microscope). Synovial tissue with factor VIII staining indicating vessel wall fluorescence (pink). **B:** Division of vessel size using digital imaging analysis based on specified generated gates with colour differentiation. Blue / Green - large, Red - medium, Grey - small). **C:** Corresponding vascular histology stained with vWF, CD68 immunohistochemistry and knee power doppler images for the midline supra-patella pouch (SPP). VWF and CD68 staining at 10x magnification (Olympus BX60 microscope). US images from GE logiq 9 machine with 12 MHz probe. High, intermediate and low levels of vascularity and inflammation indicated.

QT-PCR of endothelial specific genes

Total RNA was extracted from the remaining portion of synovial tissue stored in RNA later, using the RNeasy Mini Kit (Qiagen, Chatsworth, CA)), with on column DNase I digestion to avoid genomic DNA contamination. Seven of the thirteen (7/13) patients had additional tissue available for RNA extraction. cDNA was generated from 1 ug of RNA using the Thermoscript RT-PCR System (Invitrogen, San Diego, CA). QT-PCR was performed to detect mRNA expression levels of Ang-1, Ang 2, VEGF-A, VEGF-C Tie-2 and VEGFR3. The RT-PCR was run in triplicate with an equal loading of 20 ng of cDNA/well. Results were analysed after 40 cycles of amplification using the ABI PRISM 7900HT Sequence Detection System Version 3. Relative quantification was measured using the Comparative Ct (Threshold Cycle) Method. cDNA from human placenta was used as a positive control.

Statistics

Statistical analysis was performed with SPSS version 16. Demographic characteristics of patients are described with mean and interquartile ranges. Correlations between variables were expressed by Spearman's rho test. Multiple linear regression was performed to analysis the relationship between ultrasound parameters and vascular area, immunohistochemistry and gene expression. P values <0.05 were taken as statistically significant.

Results

Patient demographics

12 patients were biopsied (9 female, 3 male) with a mean age of 47 (IQ 37–57). All patients had symptoms of less than 12 months duration with an average of 7 months from symptom onset to recruitment. 5 patients (42%) were seropositive for Rheumatoid factor with 4 patients (33%) being positive for anti-CCP antibodies at presentation. The median DAS28 score was 5.41 (IQ 4.46-6.34), Table 1.

Table 1 Patient demographics (n = 12)

	N (%)
Gender	
- Female	9 (75)
- Male	3 (25)
Age	
(years) median	47 (IQ 37–57)
Disease duration	
(months) median	7.2 (IQ 4.9-9.5)
Serology	
- Rheumatoid factor	5 (41.6)
- Anti-CCP	4 (33.3)
DAS28 (ESR)	5.41 (IQ 4.46-6.34)
Inflammatory markers	
- ESR	43 (IQ 31–55)
- CRP	23 (IQ 18–28)
NSAID use	4 (33.3)

All patients were recruited from an early arthritis clinic with symptom onset less than 1 year with a mean DAS28 score of 5.41. Disease duration taken from the onset of initial symptoms. 42% of patients were RF factor positive, 33% anti-CCP positive. A third of patients were receiving anti-inflammatory medication prior to recruitment. Numbers are reported with percentages otherwise mean and interquartile range are used where specified. RF - Rheumatoid Factor, CCP - cyclic citrullinated peptide, ESR - erythrocyte sedimentation rate, CRP - C-reactive protein, IR – Interquartile range, NSAID - Non-steroidal anti-inflammatory drug.

Vascularity, gene expression and ultrasound parameters are stable within the supra-patella pouch

The three areas of the supra-patella pouch were analyzed for angiogenic gene expression, vascular density and ultrasound parameters. Within the SPP there was no significant variation in TNF- α expression (Kruskal-Wallis; $p = 0.31$), (Figure 2A). There was no significant difference found in the gene expression profile for any other angiogenic / lymphangiogenic factors or pro-inflammatory cytokines examined. In addition, there was no significant difference in the vascular area measurement in each region, although there was a tendency for the lateral compartment to have slightly greater values than the medial and middle compartments (Figure 2B). No difference was detected in the ultrasound parameters within the SPP pouch although again, higher levels of PQuant and PSS were noted in the lateral compartment along with higher levels of SQuant and SSS (Figure 2C and D). The ratio of PQuant / SQuant remained stable throughout the three regions of interest with no significant difference detected between regions (Figure 2E).

Figure 2 No significant variation of ultrasound, vascular area and gene expression between each region of the supra patella pouch (SPP). A: TNF alpha expression by by each region of interest within the SPP. (Kruskal-Wallis $p = 0.31$) **B:** PQuant (pixels) by each region of interest within the SPP. (Kruskal-Wallis $p = 0.27$) **C:** SQuant (pixels) by each region of interest within the SPP (Kruskal-Wallis $p = 0.19$) **D:** Synovial vascular area / mm² by by each region of interest within the SPP. (Kruskal-Wallis $p = 0.09$) **E:** PQuant/SQuant ratio by each region of interest within the SPP (Kruskal-Wallis $p = 0.44$).

Grey scale and power Doppler synovitis correlate with angiogenic, lymphangiogenic gene expression and sub lining macrophage infiltrate

Quantitative power Doppler assessment correlated well with TNF- α , IL-1 β and IL-6 gene expression (Spearman's rho - 0.61, 0.69 and 0.59 respectively). Good correlation was also demonstrated with angiogenic factors such as VEGF-A and VEGF-R3 (Figure 3A-D). Quantitative synovial thickness area correlated significantly with pro-inflammatory cytokine expression and angiogenic factors such as VEGF-A, Angiopoietin 2 and Tie 2 (Figure 3E-H). With respect to lymphangiogenesis, a significant correlation was confirmed with synovial thickness area and VEGF-R3, VEGF-C, and Podoplanin, a lymphatic endothelial marker (Spearman's rho - 0.61, 0.62 and 0.71 respectively). A modest correlation was also demonstrated with CD68SL macrophage infiltration and quantitative ultrasound assessments (PQuant, SQuant, PDHi). Table 2 provides an overview of the correlation matrix of US parameters, angiogenic, lymphangiogenic factors and cellular mediators of inflammation.

Figure 3 PQuant and SQuant correlate with angiogenic and lymphangiogenic factors.

Graphical representation of PQuant and SQuant (measured in pixels) relationship with VEGFa, Angiopoietin 2, IL-1b and VEGF-R3. Regression line and 95% CI shown in each graph. **A:** PQuant correlated with VEGFa on the y - axis (Spearman r = 0.52). **B:** PQuant correlated with Angiopoietin 2, (Spearman r = 0.61). **C:** PQuant correlated with IL-1b, (Spearman r = 0.68). **D:** PQuant correlated with VEGF-R3, (Spearman r = 0.61). **E:** SQuant correlated with VEGFa on the y - axis (Spearman r = 0.56). **F:** SQuant correlated with Angiopoietin 2, (Spearman r = 0.74). **G:** SQuant correlated with IL-1b, (Spearman r = 0.81). **H:** SQuant correlated with VEGF-R3, (Spearman r = 0.61).

Table 2 Correlation matrix of US parameters with angiogenic, lymphangiogenic cytokines expression and cellular infiltration

US parameter	PSS	SQuant	PQuant	PDHi	PQuant / SQuant
TNF-alpha	0.46*	0.74*	0.61*	0.60*	0.59*
IL-6	0.30	0.69*	0.59*	0.56*	0.57*
IL-1 beta	0.47*	0.81*	0.68*	0.64*	0.67*
Podoplanin	0.19	0.71*	0.43	0.15	0.32
Angiopoietin 1	0.4	0.37	0.22	0.11	0.23
Angiopoietin 2	0.5	0.74*	0.61*	0.46	0.56*
VEGF-R3	0.50*	0.61*	0.55*	0.36	0.47
VEGF-C	0.2	0.62*	0.39	0.14	0.29
VEGF-A	0.5	0.56*	0.52*	0.48*	0.54*
Tie-2	0.3	0.51*	0.44	0.19	0.34
Synovitis score	0.25	0.18	0.27	0.48*	0.31
CD68SL	0.29	0.35*	0.40*	0.51*	0.40*
CD68L	0.12	0.46*	0.18	0.33	0.09
CD20	0.02	0.24	0.25	0.38*	0.22

All correlation's performed using Spearman's rho. Values marked * are significant with p <0.05. SQuant correlated with the majority of pro-inflammatory cytokines, angiogenic, lymphangiogenic gene expression and macrophage lining and sublining infiltration. PSS – Power Doppler semi-quantitative score, SQuant - quantitative synovial thickness area, PQuant - quantitative power Doppler area, PDHi - quantitative thresholded Power Doppler area, TNF - Tumor necrosis factor, IL - interleukin, VEGF - Vascular endothelial growth factor, Tie - Tyrosine kinase (predominant endothelial cell expression), CD68SL - macrophage marker (synovial sublining layer), CD68L - macrophage marker (synovial lining layer).

Synovial vascular area is a predictor of Power Doppler signal

Quantitative and semi-quantitative US parameters were correlated with synovial vascular density and blood vessel number density. Quantitative power Doppler area correlated with synovial vascular area / mm² and blood vessel no. / mm² (Spearman's rho - 0.73 and 0.53 respectfully) - Figure 4A & B. All US parameters positively correlated with both histological assessments of synovial vascularity except for blood vessel number / mm² which did not correlate significantly with semi-quantitative PSS score. Linear regression shows a positive relationship between quantitative power Doppler area assessment and histological synovial vascular area / mm² (r^2 - 0.49). Division and analysis of the synovial vascular area by size of vessel demonstrated that medium sized vessels contributed most to the overall vascular area (79%) within each tissue specimen with small and large vessels contributing on 9.5% and 11.5% respectively. A significant correlation between the high intensity Doppler signal (PDHi) and medium sized vessels overall area was demonstrated (Spearman's rho - 0.55) - Figure 4C.

Figure 4 Synovial vascular predicts Doppler signal within the knee joint. A: Qualitative Doppler assessment (PQuant) correlates with synovial vascular density within the SPP (Spearman r - 0.73) **B:** PQuant correlates with blood vessel density (Spearman r - 0.42). **C:** Thresholded doppler signal for high intensity signal (PDHi) correlates with medium-sized vessel vascular area (Spearman r - 0.56).

Discussion

For patients with suspected inflammatory arthritis undergoing US examination, the detection of grey scale synovial thickening and power Doppler signal within synovial joints is an important aspect of the disease assessment. An appreciation of the ultrasonographic histopathological correlates is essential to the interpretation of these findings in the clinical setting. To minimize the influence of treatment effects in this patient population, patients naive to therapy (including corticosteroids and disease modifying drugs) were recruited. All had active rheumatoid disease with a moderate to high DAS 28 score prior to biopsy and a knee joint which was deemed clinically inflamed.

In this study, histologically assessed synovial vascular area was an independent predictor of ultrasound assessment of power Doppler signal as assessed by PQuant and PDHi. Assessing the relationship of PQuant to synovial vascularity in this study differed from previous reports. Synovial vascularity has previously been assessed macroscopically, with immunohistochemistry staining of factor VIII and by a semi-quantitative ordinal scale [11-13,15,20]. In this study we favored a quantitative approach to tissue assessment with the vascular area being scored using Digital Imaging Analysis. This has a number of advantages including scoring standardisation and providing a fractional vascular area assessment in addition to a measure of the vessel number and density. In addition to vascular density, a correlation was also detected between Power Doppler signal and pro-inflammatory cytokines (IL-1 β and TNF- α). This may suggest that other factors exert influence over the generation of Doppler signal in addition to the available synovial vascular networks. It is likely that these vasoactive cytokines contribute by exerting a degree of control over the afferent vascular tone, modifying the local blood flow. The correlation of other angiogenic factors (such as VEGF-A, Tie2 and Ang 2, but not with Ang 1) with both synovial thickness and power Doppler, may indicate a profile of synovial tissue primed for neovascularisation. Up-

regulation of VEGF-A and Ang 2 in this context may be an important factor in neovascularization within the rheumatoid joint. Similarly, over expression of VEGF-A and Ang2 has a positive effect on tumour growth while over expression of Ang1 reduces tumor expansion [21,22]. We also demonstrate that expression of lymphangiogenic factors correlated with ultrasound parameters and in particular synovial area assessment. Lymphangiogenesis is an important process in tissue development and regulation with VEGF-C and its receptor VEGF-R3 known to be important factors in this process [8,23]. The association with the quantitative synovial area score may suggest that this is seen within an expanding, inflamed synovium. However, a report from Polzer et al. suggested that lymphangiogenesis was encouraged following treatment with anti-TNF alpha therapy with a greater expression of lymphatic vessels in synovial tissue when examining pre and post treatment synovial tissue [10]. The expression of VEGF-C and VEGF-R3 however were not specifically commented upon in this study. The angiogenic / lymphangiogenic profile data presented here, however, is cross-sectional limiting any conclusions regarding the regulation of these factors following treatment or any change in their relationship with US assessment.

Histological parameters and angiogenic gene expression demonstrated variation within the suprapatella pouch. Furthermore, the US parameters did reveal a higher average signal in the lateral compartment of the joint. The small number of patients in this study, and subsequent limited gene expression data available in 7 out of 12 patients, means that a conclusion regarding the variation in gene expression, ultrasound parameters and histology through out the joint space is problematic. Whilst none of these comparisons reached statistical significance, the small number of patients within this study is likely to be underpowered to detect a real difference.

Synovial hypertrophy, as assessed by US, consists of a number of cellular elements (resident and migratory), interstitial fluid, connective tissue and a vascular network. This study shows a positive correlation with both cellular elements such as CD68SL macrophages, pro-inflammatory cytokines and both angiogenic and lymphangiogenic factors. This cocktail of cellular infiltration and cytokines promote an inflammatory environment responsible for many the changes taking placed within the joint.

Conclusion

In this study of patients with early Rheumatoid Arthritis, we demonstrate a clear relationship between power Doppler signal, histologically determined synovial vascular area and angiogenic gene expression. Grey scale assessment of synovial thickness also correlated with cellular markers of synovial inflammation and pro-inflammatory cytokines. Therefore, the assessment of synovial joint inflammation in early arthritis, by ultrasound, has considerable validity. How these relationships alter and potentially evolve following therapeutic intervention can only be dissected further in a prospective fashion.

Abbreviations

ANG, Angiopoietin; CCP, cyclic citrullinated peptide; CRP, C-reactive protein; DAS, disease activity score; DMARD, disease-modifying antirheumatic drug; ESR, erythrocyte sedimentation rate; HAQ, Health Assessment Questionnaire; ICC, intraclass correlation coefficient; IL, interleukin; OMERACT, Outcome Measures in Rheumatology Clinical Trials; PDHi, power Doppler threshold area of high signal; PQuant, Power Doppler quantitative area; PSS, power Doppler Semi-quantitative Score; RA, rheumatoid arthritis; RF, rheumatoid factor; ROI, region of interest; RT-PCR, Real time polymerase chain reaction; SJC, swollen joint count; SPP, suprapatella pouch; SQuant, synovial thickness quantitative area; SSS, Synovial Semi-quantitative Score; Tie - Tyrosine kinase, TJC, tender joint count; TNF, tumour-necrosis factor; US, ultrasound; VEGF, vascular endothelial growth factor.

Competing interests

The authors declare that they have no competing interest.

Authors' contributions

SK, MB, FH, NN, DP, MDC and CP contributed to the conception and design of the study. MDC, SK, DP, and AIM acquired the clinical data. ArM, SR and RH were responsible for synovial tissue processing, immunohistochemistry and QT-PCR. LZ was responsible for the statistical analysis of the results. All authors contributed to the interpretation of the data. SK, MB, LZ, FH drafted the manuscript, and all other authors revised it critically for important intellectual content. All authors read and approved the final manuscript.

Acknowledgments

We thank Mrs Victoria Katsande, Rheumatology Research Nurse for her assistance in collection of the data.

Funding

Funding of this study was received from Arthritis Research UK – grant.

References

1. Koch AE. The role of angiogenesis in rheumatoid arthritis: recent developments. *Ann Rheum Dis.* 2000;59:i65–71.
2. Koch AE, Distler O. Vasculopathy and disordered angiogenesis in selected rheumatic diseases: rheumatoid arthritis and systemic sclerosis. *Arthritis Res Ther.* 2007;9:S3.
3. Mould AW, Tonks ID, Cahill MM, Pettit AR, Thomas R, Hayward NK, et al. Vegfb gene knockout mice display reduced pathology and synovial angiogenesis in both antigen-induced and collagen-induced models of arthritis. *Arthritis Rheum.* 2003;48:2660–9.

4. Lee S, Chen TT, Barber CL, Jordan MC, Murdock J, Desai S, et al. Autocrine VEGF signaling is required for vascular homeostasis. *Cell*. 2007;130:691–703.
5. Bodolay E, Koch AE, Kim J, Szegedi G, Szekanecz Z. Angiogenesis and chemokines in rheumatoid arthritis and other systemic inflammatory rheumatic diseases. *J Cell Mol Med*. 2002;6:357–76.
6. Jing Y, Ma N, Fan T, Wang C, Bu X, Jiang G, et al. Tumor necrosis factor-alpha promotes tumor growth by inducing vascular endothelial growth factor. *Cancer Invest*. 2011;29:485–93.
7. Szekanecz Z, Koch AE. Mechanisms of Disease: angiogenesis in inflammatory diseases. *Nature clinical practice*. 2007;3:635–43.
8. Xu Y, Yuan L, Mak J, Pardanaud L, Caunt M, Kasman I, et al. Neuropilin-2 mediates VEGF-C-induced lymphatic sprouting together with VEGFR3. *J Cell Biol*. 2010;188:115–30.
9. Haiko P, Makinen T, Keskitalo S, Taipale J, Karkkainen MJ, Baldwin ME, et al. Deletion of vascular endothelial growth factor C (VEGF-C) and VEGF-D is not equivalent to VEGF receptor 3 deletion in mouse embryos. *Mol Cell Biol*. 2008;28:4843–50.
10. Polzer K, Baeten D, Soleiman A, Distler J, Gerlag DM, Tak PP, et al. Tumour necrosis factor blockade increases lymphangiogenesis in murine and human arthritic joints. *Ann Rheum Dis*. 2008;67:1610–6.
11. Walther M, Harms H, Krenn V, Radke S, Kirschner S, Gohlke F. Synovial tissue of the hip at power Doppler US: correlation between vascularity and power Doppler US signal. *Radiology*. 2002;225:225–31.
12. Walther M, Harms H, Krenn V, Radke S, Faehndrich TP, Gohlke F. Correlation of power Doppler sonography with vascularity of the synovial tissue of the knee joint in patients with osteoarthritis and rheumatoid arthritis. *Arthritis Rheum*. 2001;44:331–8.
13. Schmidt WA, Volker L, Zacher J, Schlafke M, Ruhnke M, Gromnica-Ihle E. Colour Doppler ultrasonography to detect pannus in knee joint synovitis. *Clin Exp Rheumatol*. 2000;18:439–44.
14. Fiocco U, Ferro F, Vezzu M, Cozzi L, Checchetto C, Sfriso P, et al. Rheumatoid and psoriatic knee synovitis: clinical, grey scale, and power Doppler ultrasound assessment of the response to etanercept. *Ann Rheum Dis*. 2005;64:899–905.
15. Andersen M, Ellegaard K, Hebsgaard JB, Christensen R, Torp-Pedersen S, Kvist PH, et al. Ultrasound colour Doppler is associated with synovial pathology in biopsies from hand joints in rheumatoid arthritis patients: a cross-sectional study. *Ann Rheum Dis*. 2014;73:678–83.
16. Kelly S, Humby F, Filer A, Ng N, Di Cicco M, Hands RE, et al. Ultrasound-guided synovial biopsy: a safe, well-tolerated and reliable technique for obtaining high-quality synovial tissue from both large and small joints in early arthritis patients. *Ann Rheum Dis*. 2015;74:611–7.

17. Image J. Image processing and analysis in java. <http://rsb.info.nih.gov/ij/>.
18. Krenn V, Morawietz L, Burmester GR, Kinne RW, Mueller-Ladner U, Muller B, et al. Synovitis score: discrimination between chronic low-grade and high-grade synovitis. *Histopathology*. 2006;49:358–64.
19. Tak PP, Smeets TJ, Daha MR, Kluin PM, Meijers KA, Brand R, et al. Analysis of the synovial cell infiltrate in early rheumatoid synovial tissue in relation to local disease activity. *Arthritis Rheum*. 1997;40:217–25.
20. Fiocco U, Ferro F, Cozzi L, Vezzu M, Sfriso P, Checchetto C, et al. Contrast medium in power Doppler ultrasound for assessment of synovial vascularity: comparison with arthroscopy. *J Rheumatol*. 2003;30:2170–6.
21. Holash J, Maisonpierre PC, Compton D, Boland P, Alexander CR, Zagzag D, et al. Vessel cooption, regression, and growth in tumors mediated by angiopoietins and VEGF. *Science (New York NY)*. 1999;284:1994–8.
22. Holash J, Wiegand SJ, Yancopoulos GD. New model of tumor angiogenesis: dynamic balance between vessel regression and growth mediated by angiopoietins and VEGF. *Oncogene*. 1999;18:5356–62.
23. Raica M, Cimpean AM, Ceausu R, Ribatti D. Lymphatic microvessel density, VEGF-C, and VEGFR-3 expression in different molecular types of breast cancer. *Anticancer Res*. 2011;31:1757–64.



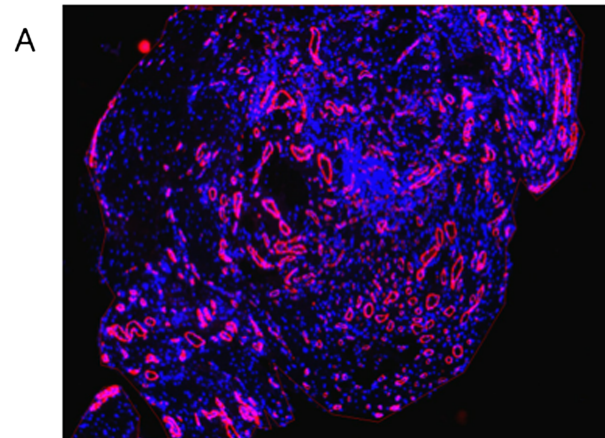

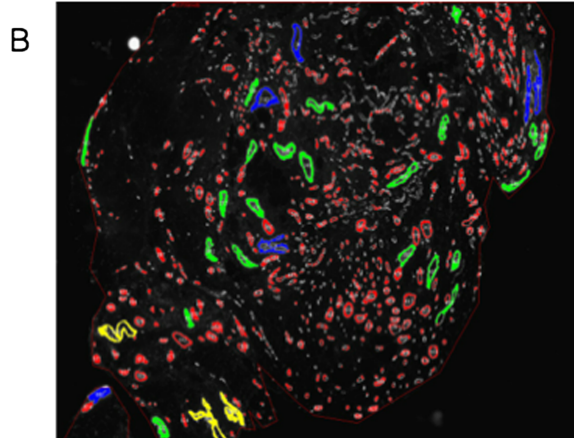

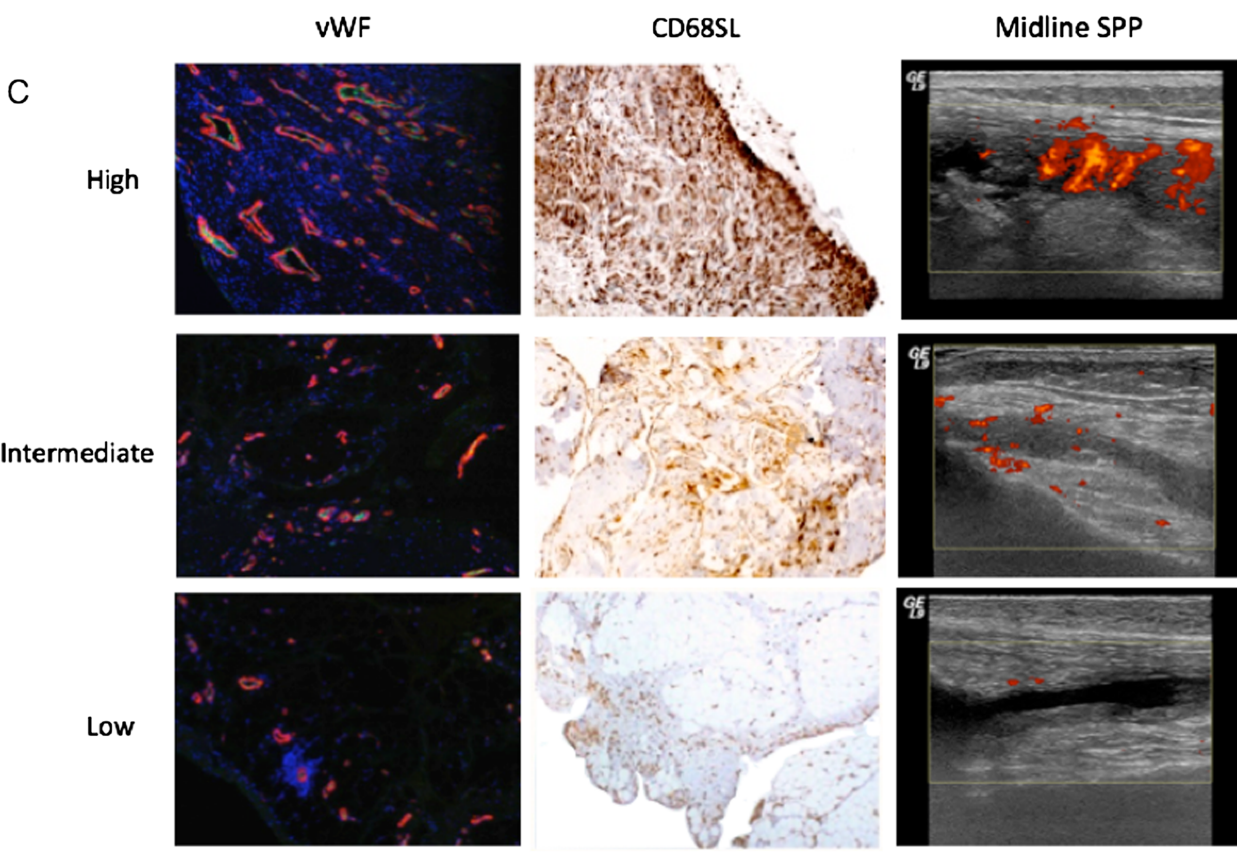

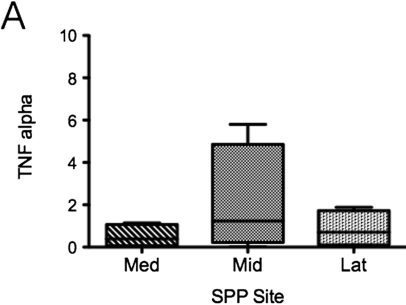

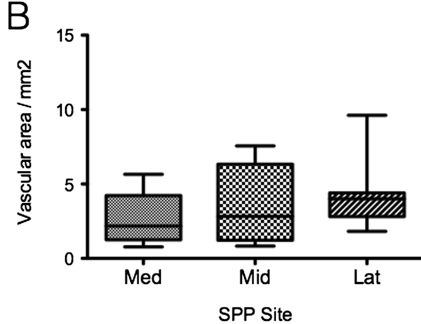

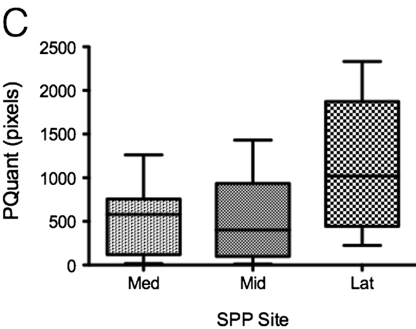

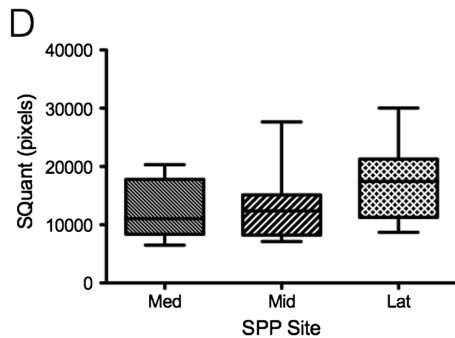

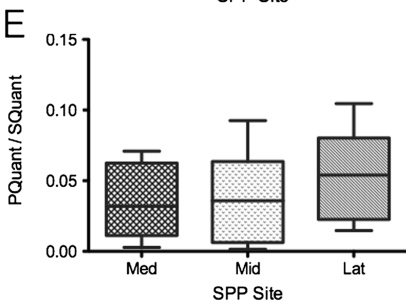

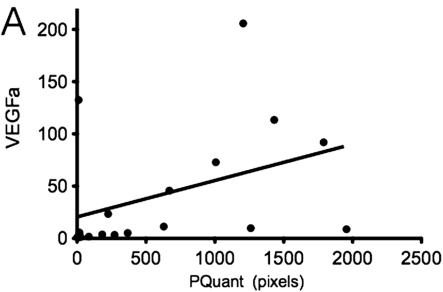

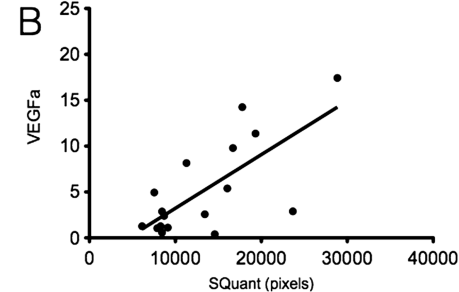

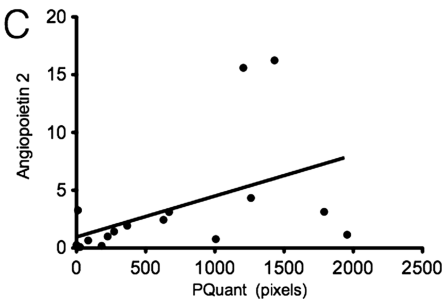

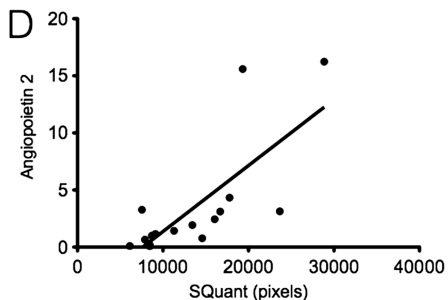

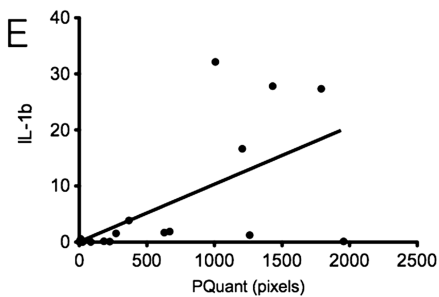

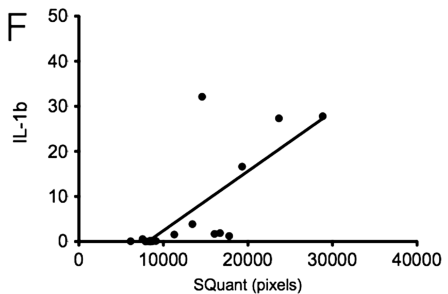

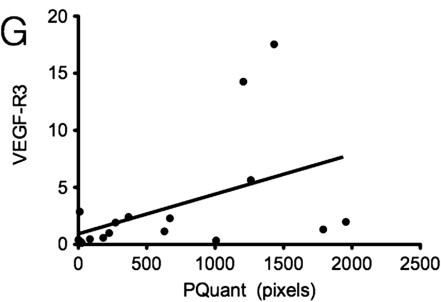

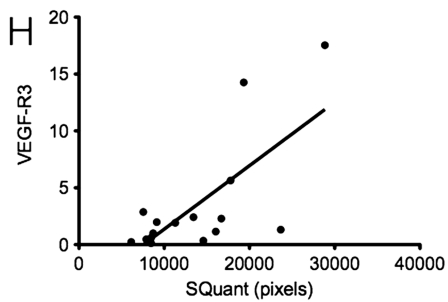

A



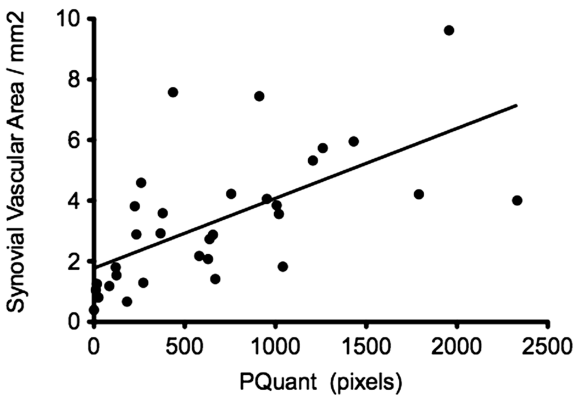

B



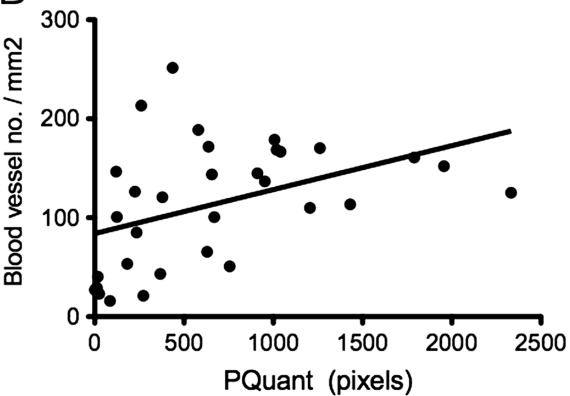

C

